

Dental ADEX

CDCA Dental Hygiene (ADEX)

For More Information – Visit link below:

<https://www.examsempire.com/>

Product Version

1. Up to Date products, reliable and verified.
2. Questions and Answers in PDF Format.



<https://examsempire.com/>

Visit us at: <https://www.examsempire.com/adex>

Latest Version: 6.1

Question: 1

A role of the soft palate is:

- A. Closure of the nasal passage
- B. Carrying all sensations between the mandibular teeth and the tongue
- C. Dividing the infraorbital structures
- D. Aligning the palatine nerves

Answer: A

Explanation:

The soft palate is a flexible, muscular flap that separates the back of the nasal cavity from the mouth. Its primary role is crucial in both swallowing and speech.

During the act of swallowing, the soft palate has a vital function—it rises to close off the nasal passages. This movement prevents food or liquid from entering the nasal cavity, directing it instead towards the esophagus. Without this mechanism, swallowing would be inefficient and could lead to food entering the nasal passages, causing discomfort or choking.

The soft palate also plays a significant role in speech. It works to manage airflow and create pressure, which is essential for producing certain sounds. By controlling the passage of air through the nose or mouth, the soft palate helps in articulating consonants and in modulating the tone and quality of the voice.

In summary, while the soft palate may not be involved in carrying sensations between the mandibular teeth and the tongue, dividing infraorbital structures, or aligning palatine nerves as suggested in the other options, its function in closing the nasal passage during swallowing is critical. It ensures that the process of swallowing is safe and efficient, and it supports clear and precise speech by managing air flow through the oral and nasal cavities.

Question: 2

What is reticulation?

- A. Dark image.
- B. Dark lines.
- C. Cracked appearance.
- D. Clear image.

Answer: C

Explanation:

Reticulation in the context of photography, particularly film photography, refers to a specific effect that can occur to photographic film, resulting in a cracked appearance on the developed photos. This effect resembles a network of fine cracks or a craquelure pattern, which can be visually intriguing but often undesirable if clarity and smoothness are the goal.

The phenomenon of reticulation typically occurs due to sudden temperature changes during the film development process, especially between the developing, stopping, and fixing baths. If a film is moved from a very warm developer to a much colder stop bath, the rapid contraction of the gelatin layer of the film can cause it to crack. This is because the different layers of the film expand and contract at different rates under temperature stress.

Photographers who wish to avoid reticulation should strive to keep the temperature of their developing chemicals consistent and within recommended ranges. Conversely, some artists intentionally use reticulation to add texture and a vintage quality to their photographs. In artistic contexts, controlling the degree and pattern of cracking can be a way to create unique visual effects and add character to the photographs.

To mitigate unintentional reticulation, it is also important to gradually acclimate film to temperature changes during processing or use specialized chemicals designed to minimize the risk of this effect.

Proper handling and technique are crucial in achieving the desired outcome whether it is to prevent or encourage reticulation.

Question: 3

The circumvallate papillae has:

- A. Papillae anterior to the filiform papillae
- B. A straight line of small papillae
- C. A u-shaped row of papillae
- D. 8-10 large papillae

Answer: D

Explanation:

The circumvallate papillae are a group of specialized structures located on the human tongue, primarily involved in the sensation of taste. They are one of the several types of papillae found on the tongue's surface, each serving unique functions in oral perception and processing.

Notably, the circumvallate papillae are characterized by their sizable and distinct structure, usually numbering between eight to ten individual papillae. These papillae are arranged in an inverted V-shaped row or pattern at the back of the tongue. This specific arrangement is crucial for their function, as they are equipped with taste buds that are sensitive to various taste stimuli.

Contrary to some beliefs, the circumvallate papillae are not located at the front of the tongue. Instead, they are situated at the rear, just anterior to the sulcus terminalis—a groove that marks the division between the anterior two-thirds and the posterior one-third of the tongue. This positioning makes them distinct from the filiform papillae, which are the most numerous and cover most of the tongue's anterior portion. Filiform papillae do not contain taste buds and are primarily involved in the mechanical aspect of food manipulation.

In summary, when discussing the circumvallate papillae, it is accurate to state that they consist of 8-10 large papillae arranged in a V-shaped row at the back of the tongue. This description highlights their role and physical arrangement relative to other types of papillae, specifically noting their posterior location

to the filiform papillae and their anterior position relative to the sulcus terminalis. This anatomical and functional configuration is essential for their role in gustatory processing, contributing to our overall sense of taste.

Question: 4

Besides plastic, what is a useful barrier for light switches?

- A. Nothing.
- B. Paper.
- C. Foil.
- D. Cover.

Answer: C

Explanation:

When considering materials that can serve as barriers for light switches, plastic and foil are both commonly mentioned. Plastic film, often used for its flexibility and ease of application, can be cut and shaped to cover various surfaces effectively, providing a barrier that can protect against dust, moisture, and accidental switching.

However, foil, specifically aluminum foil, is also an excellent choice for similar applications, particularly when you need a barrier that is both flexible and durable. Foil can be manipulated easily to conform to the shape of light switches and other small areas like door handles or appliance buttons. One of the key advantages of using foil over plastic is its thickness and strength, which can offer better protection against physical damage or punctures.

Additionally, foil can act as an effective barrier against electromagnetic interference, which can be beneficial in environments where this is a concern. Its metallic properties can help shield electronic devices from external electromagnetic fields, potentially reducing the risk of malfunctions.

The ease of application is another benefit of using foil. It can be molded by hand without the need for adhesives, and it stays in place once formed around an object. This moldability makes it particularly useful for temporary applications, such as during painting or construction work, where switches might need to be temporarily covered to prevent paint splatters or dust accumulation.

In summary, while plastic films are widely used for their versatility and cost-effectiveness, aluminum foil stands out as a robust alternative for covering light switches. Its ability to be easily shaped, coupled with its durability and potential to block electromagnetic interference, makes it a practical choice in various scenarios.

Question: 5

When do the deciduous teeth start developing?

- A. During infancy.
- B. During early childhood.
- C. Before age twelve.
- D. In the fetus.

Answer: D

Explanation:

The correct answer to when deciduous teeth start developing is "In the fetus." Deciduous teeth, also commonly known as baby teeth or primary teeth, begin their development in utero, specifically during the embryonic stage of pregnancy. This initial phase of tooth development is crucial as it lays the foundation for proper oral health and the alignment of permanent teeth later in life.

Tooth development, or odontogenesis, is a complex process that starts as early as six weeks into pregnancy. At this stage, the basic structures of the future teeth are formed through a series of growth and differentiation stages involving the dental lamina and tooth buds. These structures gradually develop into the hard tissues and distinctive shapes of teeth. By the time a baby is born, the crowns of the primary teeth are almost fully formed, although the teeth themselves do not typically begin to emerge through the gums until the infant is between six months to one year old.

Interestingly, not only the primary teeth but also the beginnings of the permanent teeth form during fetal development. The tooth buds for the permanent teeth start to develop behind the primary teeth around the fourth month of gestation. This fact highlights the importance of maternal nutrition and health during pregnancy, as it can significantly influence the development and mineralization of the teeth.

In conclusion, the development of deciduous teeth starts much earlier than many might assume, occurring during the fetal stage. This early initiation is essential to ensure that children have healthy and well-formed teeth, which are vital for proper nutrition through the ability to chew food, as well as for the development of clear speech.

Question: 6

According to the x-ray, what is the condition of the patient's teeth?



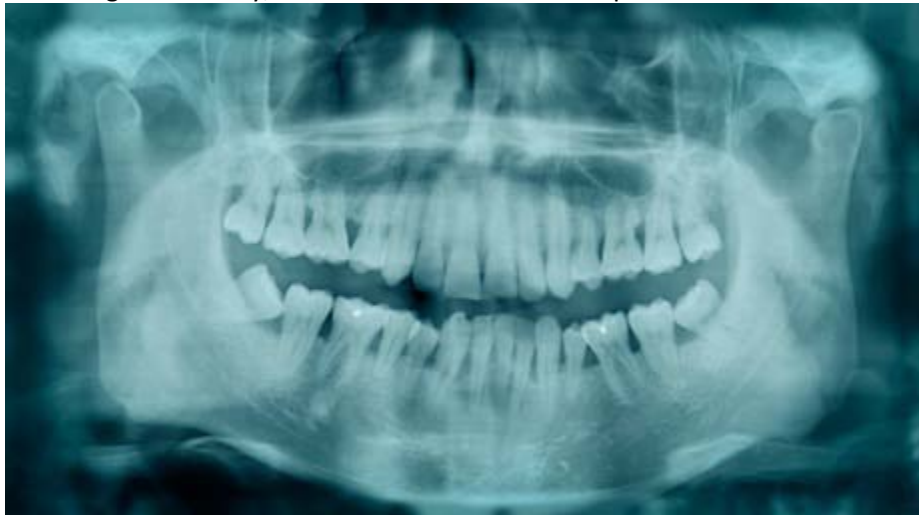

- A. They are crooked.
- B. They all have cavities.
- C. There is impaction.
- D. They are milk teeth.

Answer: A

Explanation:

It appears that you are looking for an expanded explanation about the condition of a patient's teeth based on an X-ray, as referenced in a hypothetical question. Let me provide a detailed explanation of the condition described as "They are crooked" and mention other possible dental issues visible on an X-ray.

When an X-ray shows that teeth are "crooked," it indicates that the teeth are not aligned properly in the mouth. This condition is medically referred to as malocclusion. Malocclusion can vary in severity, from slight misalignment that may not require any treatment, to severe cases that could necessitate orthodontic interventions such as braces or surgery. Crooked teeth can lead to difficulties in cleaning, which increases the risk of cavities, gum disease, and may impair proper chewing.

In addition to being crooked, the X-ray might reveal other issues such as a misaligned bite. This could manifest as an overbite, where the upper teeth extend significantly over the lower teeth; an underbite, where the lower teeth protrude past the upper teeth; or a crossbite, where some of the upper teeth sit inside the lower teeth when the mouth is closed. These conditions can affect jaw alignment and cause uneven wear on the teeth, discomfort, and even chronic jaw and headache issues.

Other common dental problems visible on an X-ray might include impaction, particularly of the wisdom teeth. Impaction occurs when a tooth fails to emerge fully into its expected position, often getting stuck against another tooth, bone, or soft tissue. If left untreated, impacted teeth can lead to infection, damage to adjacent teeth, and other oral health complications.

The mention of cavities and milk teeth, although not the correct answer in this scenario, is also relevant. Cavities appear as small dark spots or holes in the teeth on an X-ray and indicate areas where tooth decay has occurred. Milk teeth, or primary teeth, are the first set of teeth that develop in children. An X-ray might show these alongside developing permanent teeth underneath, which is a normal observation in pediatric dental X-rays.

In summary, an X-ray revealing that teeth are crooked primarily indicates malocclusion, but often, an X-ray can reveal multiple issues affecting dental health. Proper assessment by a dental professional is essential to determine the appropriate treatment for these conditions to improve oral health and functionality.

Question: 7

How long does it take for microbes to line the tubes of the water line?

- A. Hours.
- B. Days.
- C. Weeks.
- D. Minutes.

Answer: C

Explanation:

The process of microbial colonization in water lines begins almost immediately after exposure to water. Microorganisms such as bacteria are present in the water and when the water flows through the lines, these microbes start attaching to the inner surfaces of the tubes. This initial attachment can occur

within minutes of the water being introduced to the system. The ability of microbes to adhere so quickly is due to their natural propensity to attach to surfaces and form colonies.

Once the initial attachment has taken place, the microbes begin to multiply and form clusters. Over time, these clusters accumulate other bacteria, as well as fungi, algae, and protozoa, leading to the formation of a biofilm. A biofilm is a thick, slimy layer of microbial colonies that is adhered to a surface. This biofilm acts as a protective environment for the microbes, shielding them from disinfectants and other potential inhibitors present in the water.

The development of a mature biofilm can take several weeks. During this period, the biofilm becomes more complex and resilient. The structure of the biofilm allows for nutrients to circulate through it, supporting further microbial growth and stability. This robust environment can lead to issues in water lines, such as reduced flow, changes in water quality, and an increased risk of microbial contamination. In summary, while microbes begin to cling to the inner surfaces of water lines within minutes of exposure, the complete establishment of a protective and stable biofilm that thoroughly lines the tubes typically takes weeks. This biofilm formation is crucial for the microbial community as it enhances their survival and proliferation within the water line system.

Question: 8

Which size pumice abrasive would you use on particularly difficult staining?

- A. Coarse.
- B. Medium.
- C. Fine.
- D. Superfine.

Answer: C

Explanation:

To address difficult staining using pumice as an abrasive, the correct size to use is fine grit. Here's an expanded explanation of why fine pumice grit is recommended:

Pumice is a volcanic rock that is used in both industrial applications and personal care for its abrasive properties. It is formed when volcanic lava cools quickly and traps gas bubbles, creating a light, porous texture. This porous texture makes pumice an effective abrasive material, capable of scrubbing surfaces without causing significant damage.

When selecting a pumice abrasive for cleaning, the size of the grit plays a crucial role in determining its effectiveness and suitability for different types of stains or surfaces. Pumice grit sizes range from coarse to superfine, with each size serving specific purposes. Coarse grit is generally used for heavy-duty cleaning tasks such as removing rust or scaling from metals, whereas finer grits are suited for more delicate tasks, such as polishing or removing stains from surfaces that are prone to scratching.

For particularly difficult stains, such as those found on countertops, sinks, or toilets, fine pumice grit is recommended. The reason fine grit is preferable lies in its balance between abrasiveness and gentleness. Fine pumice grit is abrasive enough to tackle tough stains effectively, but it is gentle enough to avoid scratching or damaging the surface being cleaned. This balance makes it ideal for use in situations where maintaining the integrity of the surface material is important.

Additionally, fine pumice grit can reach into smaller crevices and pores of the stained surface more effectively than coarser grits. This ability to penetrate finer spaces allows it to remove more of the stain

and provide a thorough clean. Its finer particles also ensure a smoother finish, which is particularly desirable in visible areas or on surfaces that are frequently touched.

In summary, while coarser grits may initially seem like they would be more effective for difficult stains due to their rougher nature, they can often be too harsh and risk damaging the surface. Fine pumice grit, on the other hand, offers a safer and equally effective solution for tackling tough stains without compromising the surface quality. Therefore, for challenging stains that require a careful approach, fine pumice grit is the recommended choice.

Question: 9

A pediatric dentist sees a child who has rampant caries on tooth # T. Which of the following best identifies rampant caries.

- A. Fast vascular cavity preparation emerges
- B. Instant gingiva development
- C. Rapid tissue absorption around the teeth
- D. The brisk spreading of decay throughout the mouth

Answer: D

Explanation:

Rampant caries is a severe form of dental decay that spreads rapidly across multiple teeth. This condition is most commonly seen in children but can also occur in adults. The term "rampant" indicates the aggressive nature and speed with which the caries affect the teeth, often leading to extensive damage if not treated promptly.

In the context of the question, the pediatric dentist identifies rampant caries in a child at tooth # T, which refers to the mandibular right second molar. This tooth is located in the lower jaw on the right side and is one of the primary molars in children. Primary molars are crucial for maintaining the space for the upcoming permanent teeth and are instrumental in the development of proper chewing habits. The key characteristic of rampant caries is its ability to affect not just one tooth, but multiple teeth, spreading quickly through both the enamel and dentin. The decay often appears as large cavities and can lead to significant discomfort and pain. Common factors contributing to rampant caries include poor oral hygiene, frequent consumption of sugary foods and drinks, and lack of regular dental check-ups. The correct answer to the question, "The brisk spreading of decay throughout the mouth," reflects the essence of rampant caries. Unlike localized caries, which might affect one or two teeth in a specific area, rampant caries denotes a widespread occurrence of decay, signifying a more serious oral health issue that requires comprehensive treatment and possibly lifestyle changes to ensure effective management and prevention.

For a pediatric dentist, identifying and treating rampant caries early is crucial to prevent further deterioration of the child's oral health. Treatment may involve restorative procedures to repair or replace the decayed teeth and preventive measures to halt the progression of decay in other teeth. Moreover, educating parents and children about proper oral hygiene practices and the importance of regular dental visits is integral to preventing future occurrences of such extensive dental decay.

Question: 10

What is the BEST way the dental assistant can prepare the patient for the sealant process?

- A. By verbally explaining the process.
- B. By showing the patient pictures.
- C. By giving the patient a leaflet to read.
- D. By demonstrating the steps.

Answer: D

Explanation:

To determine the best way for a dental assistant to prepare a patient for the sealant process, it's important to consider the nature of the procedure and the typical patient's familiarity with dental treatments. Sealants are often applied to children's teeth to prevent decay, and for many children, this may be one of their first in-depth experiences at the dental office beyond a basic checkup.

Demonstrating the steps of the sealant process can be extremely beneficial for several reasons. First, it helps demystify the process for both the child and their parents. By visually showing what each step involves, the patient can better understand what to expect and thus feel more relaxed. Anxiety and fear stem largely from the unknown; seeing the tools and techniques in a non-threatening demonstration can alleviate some of that apprehension.

Furthermore, a demonstration can be interactive, allowing for real-time questions and answers. This interaction is not only reassuring but also educational, which is particularly important for young patients and their parents. They can learn why each step is necessary and how it contributes to dental health, which can make them more cooperative and supportive of the procedure.

While other methods such as verbally explaining the process, showing pictures, or giving out leaflets can also be helpful, they might not be as effective as a demonstration. Verbal explanations may not be fully comprehended by younger patients due to their limited attention span and understanding. Pictures, although visually helpful, lack the dynamic element of a live demonstration where patients can observe the actual movement and hear the sounds of the equipment. Leaflets provide a tangible reference that patients can take home, but they require literacy and may not fully capture a child's interest or address their immediate emotional needs during the dental visit.

In conclusion, demonstrating the steps of the sealant process is likely the most effective way to prepare a patient, especially a child. This approach addresses both the informational needs and the emotional comfort of the patient and their parents, making it the best choice in creating a positive and informative dental visit. This method ensures that the patient is not only prepared intellectually but is also reassured, which can facilitate a smoother and more successful dental procedure.

Thank You for Trying Our Product

Special 16 USD Discount Coupon: NSZUBG3X

Email: support@examsempire.com

**Check our Customer Testimonials and ratings
available on every product page.**

Visit our website.

<https://examsempire.com/>